

Larynx behind  
Thyroid cartilage

Pyramidal Lobe

Right and left lobes

Isthmus of thyroid

Trachea

Copyright © The McGraw-Hill Companies, Inc. Permission required for reproduction or display.



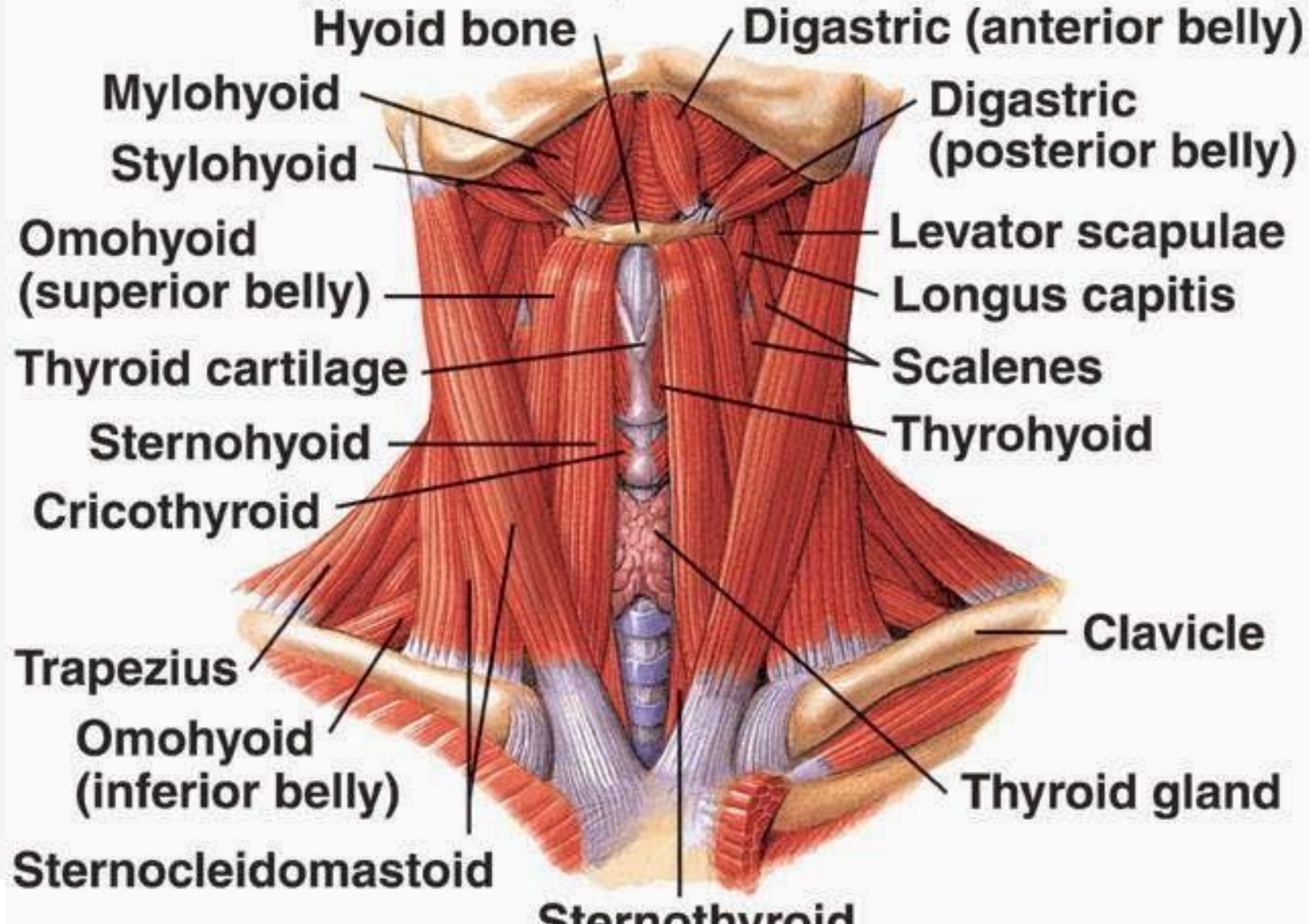

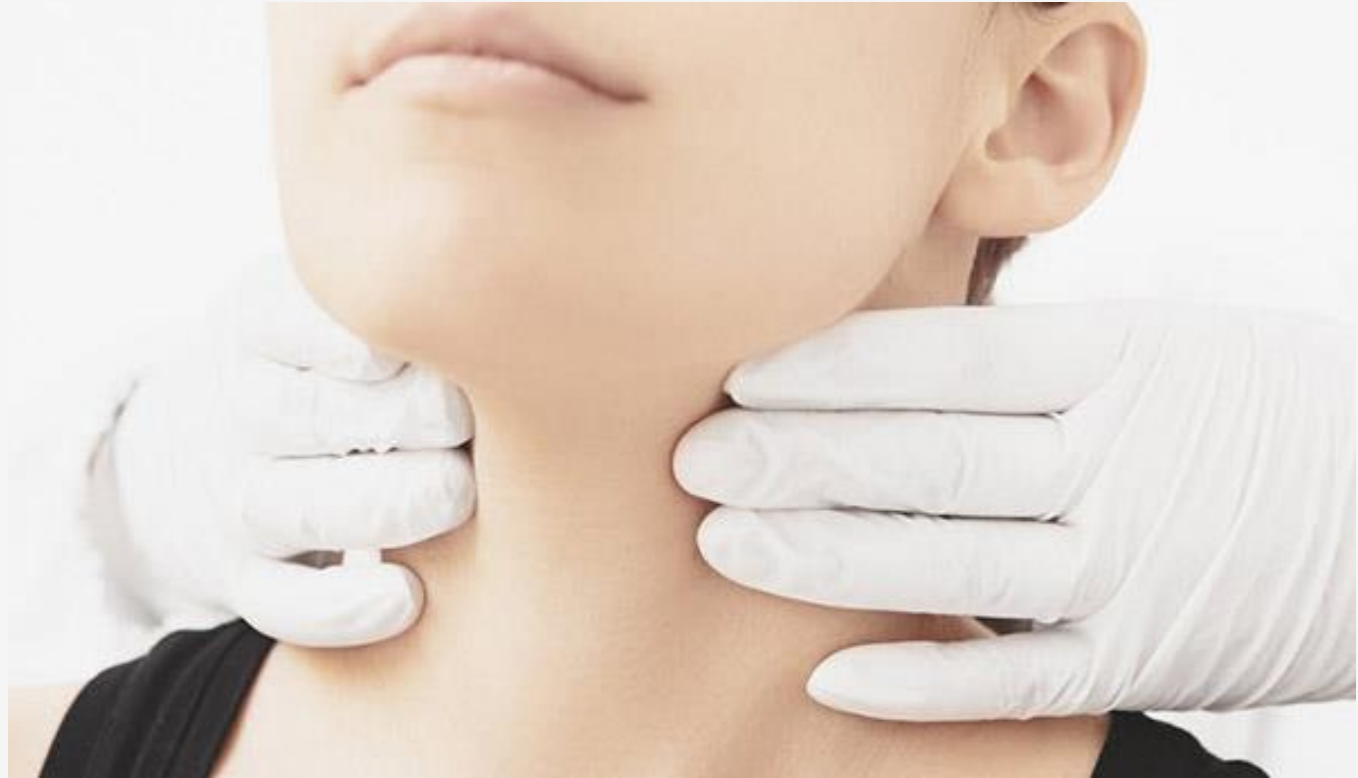

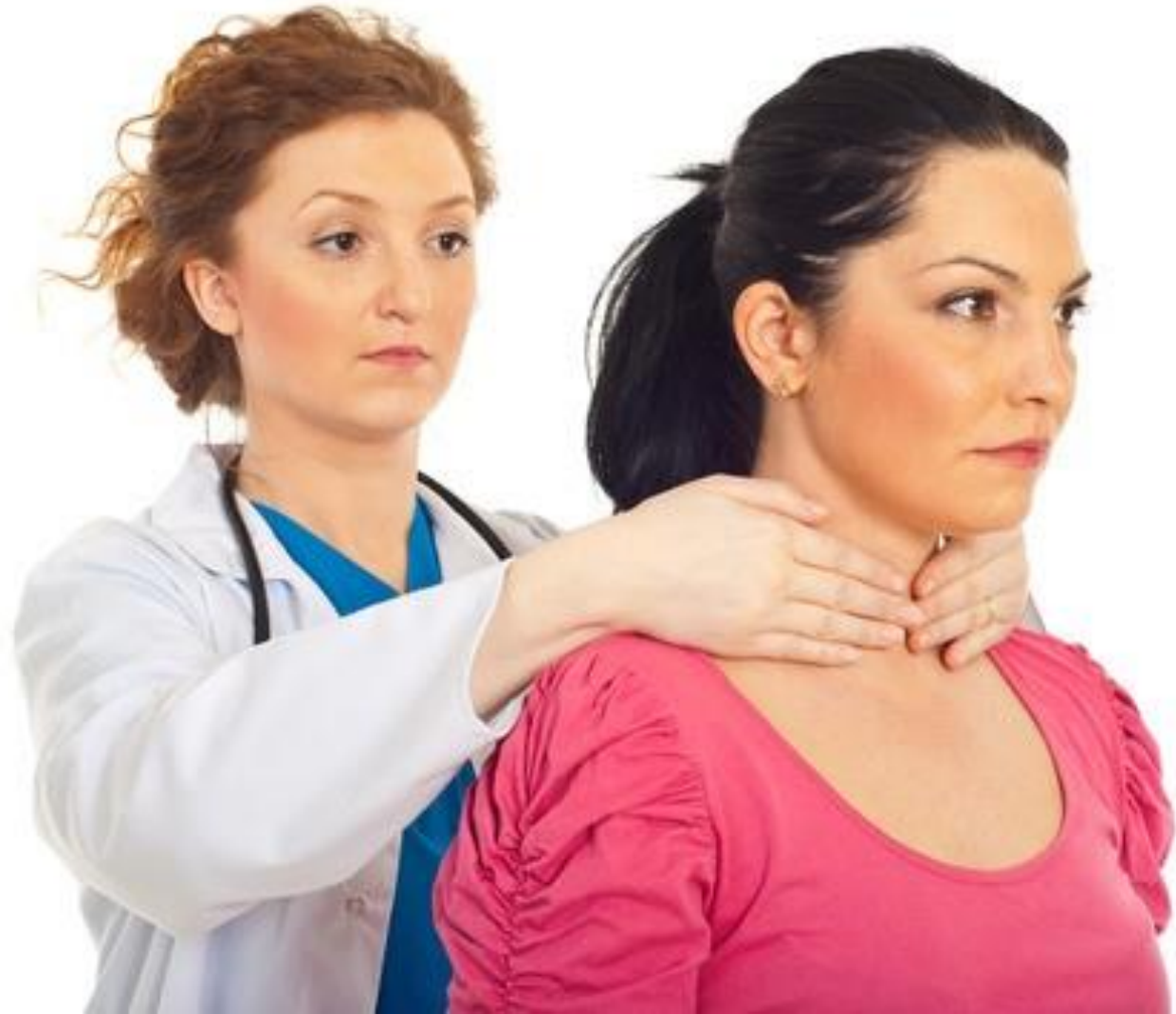

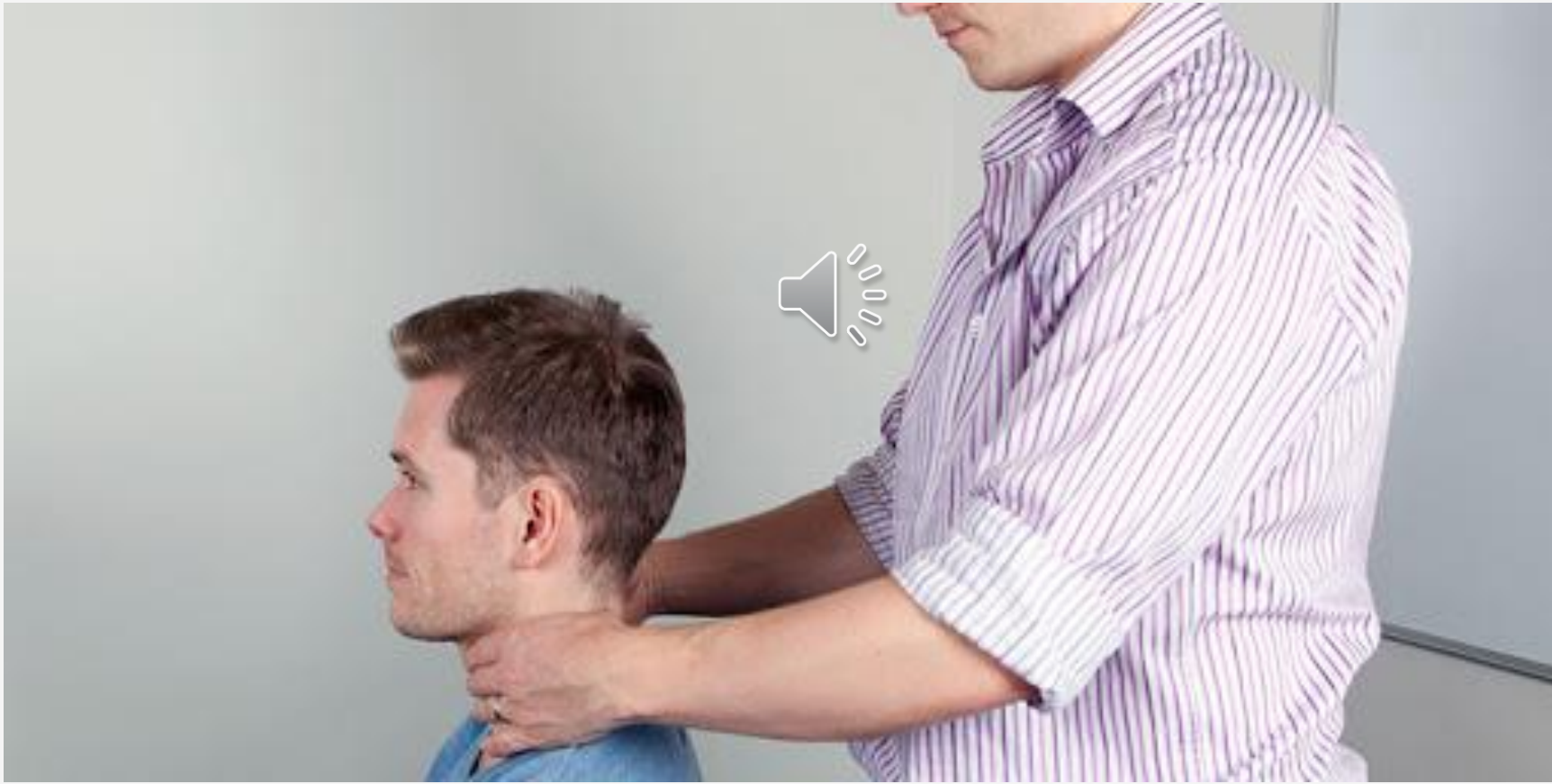

# ندول تیروئید و انواع آن



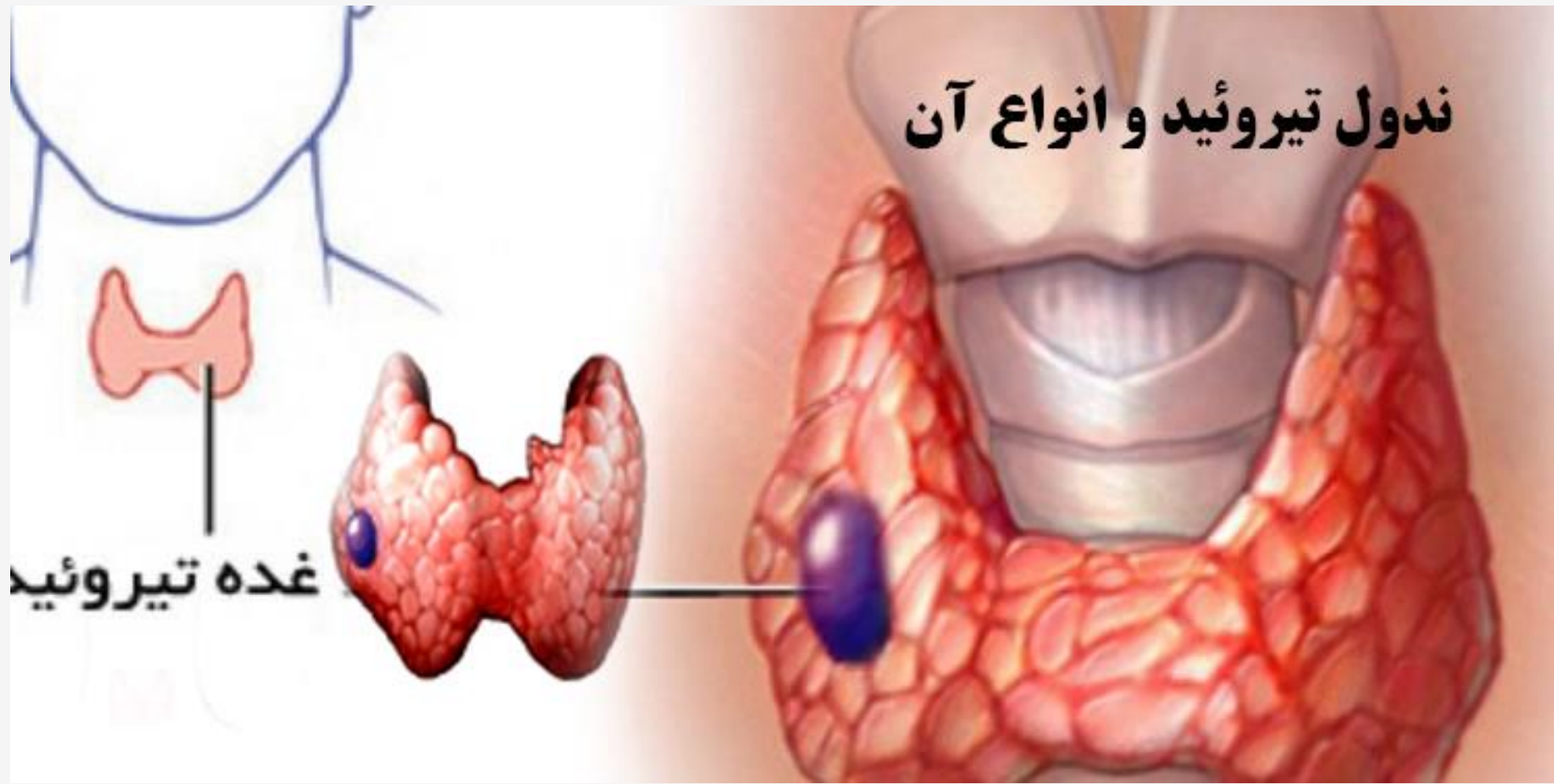

غده تیروئید





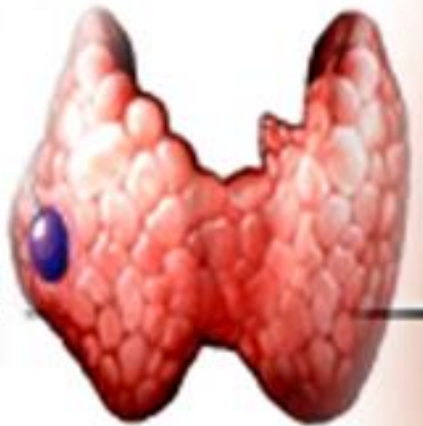

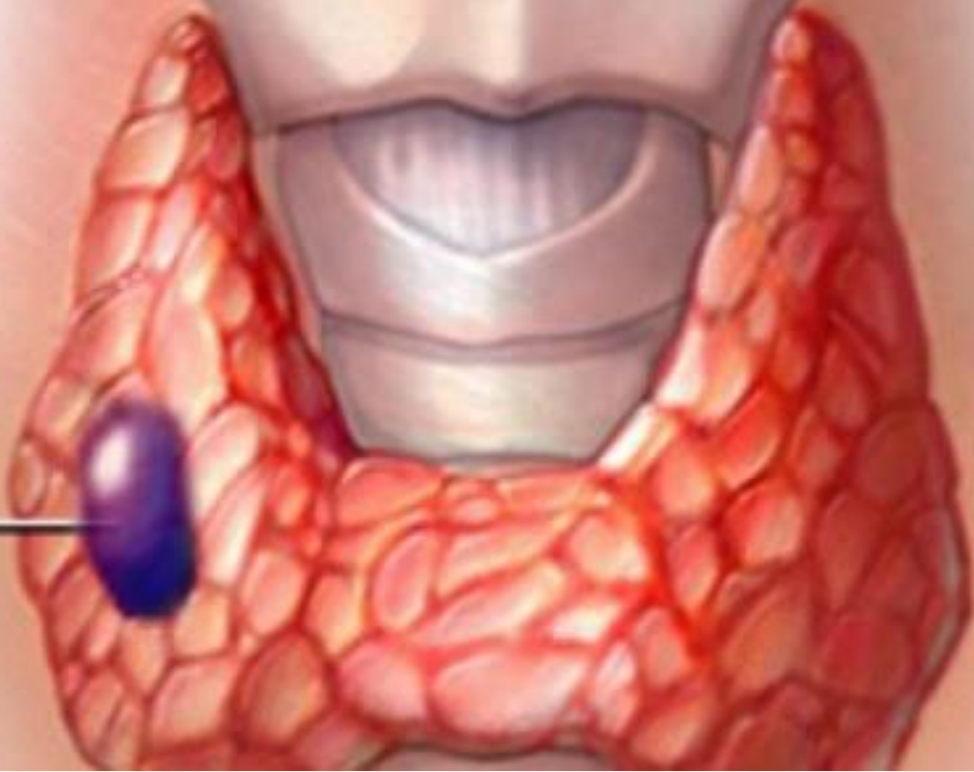

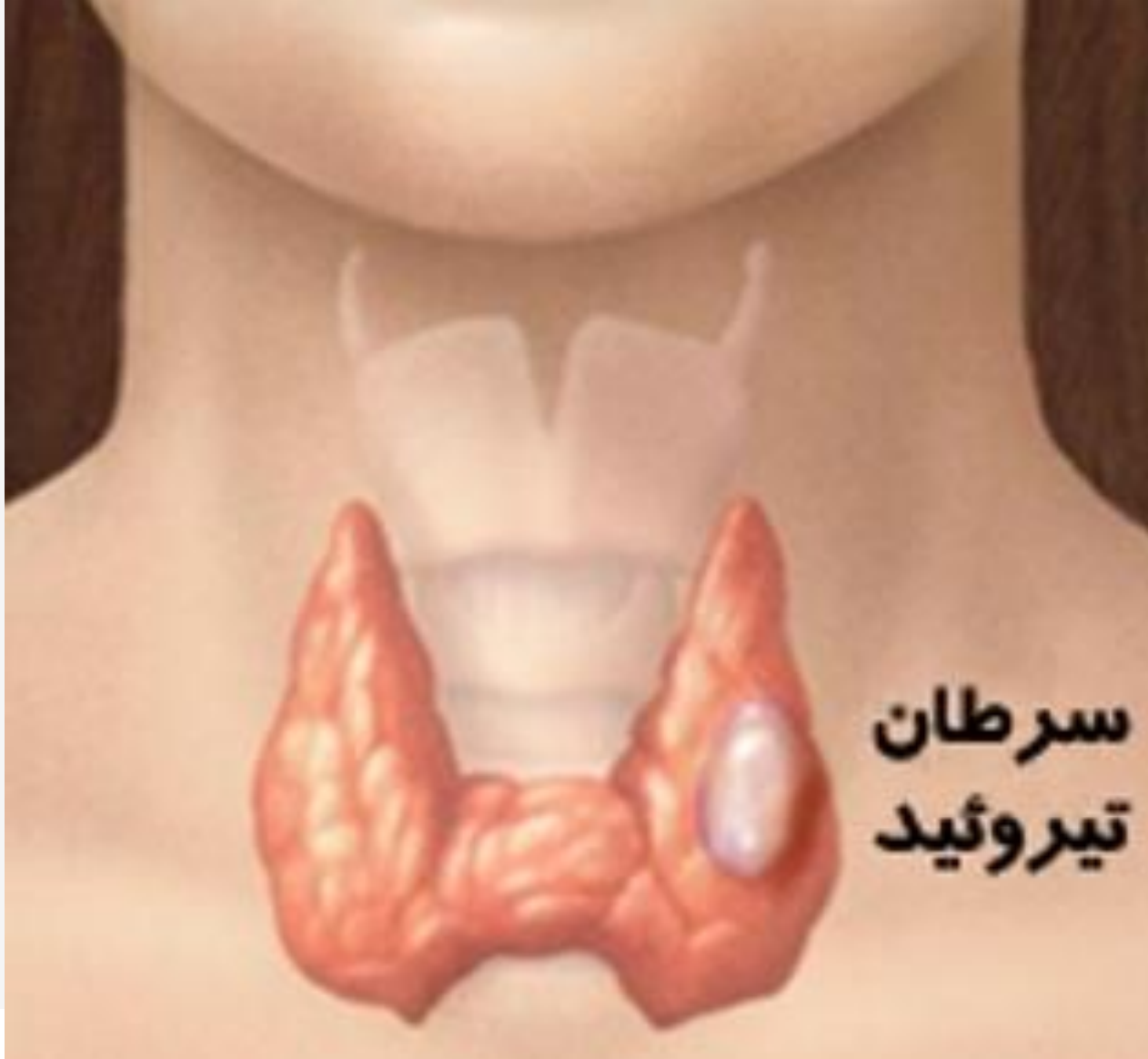

سرطان  
تیروئید



گواتر

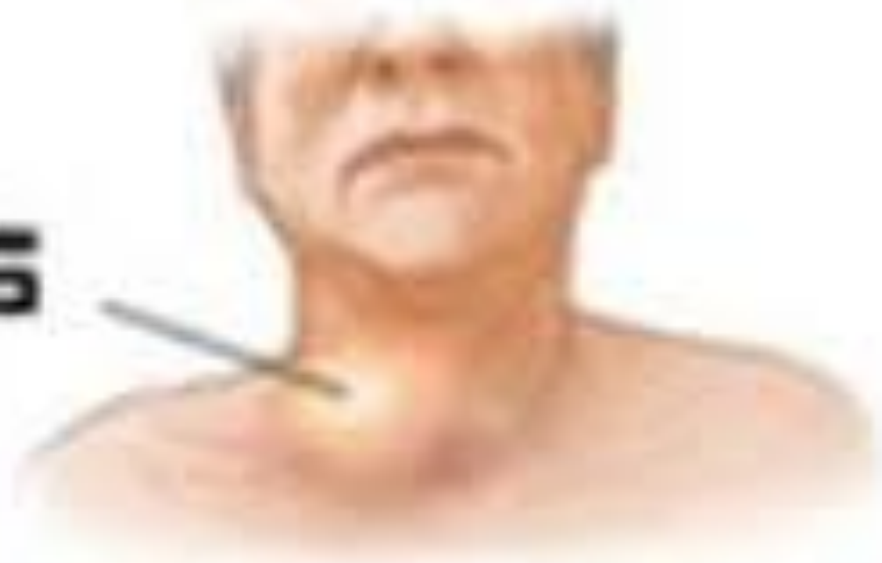

غده ی

تیروئید

طبیعی





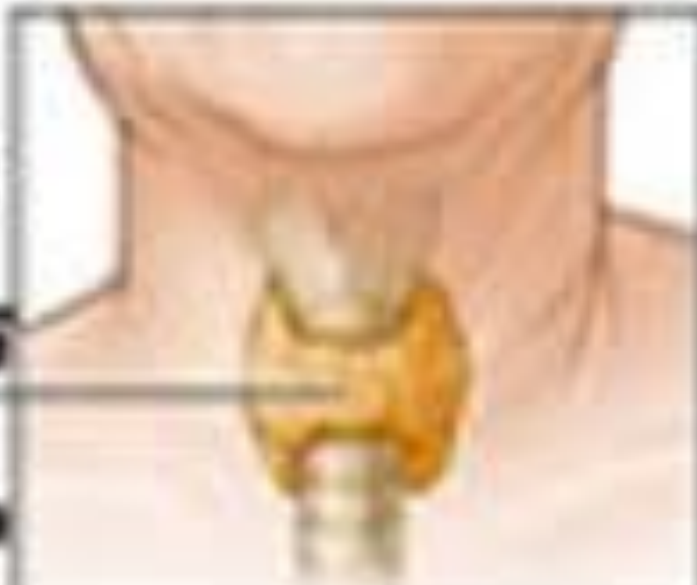

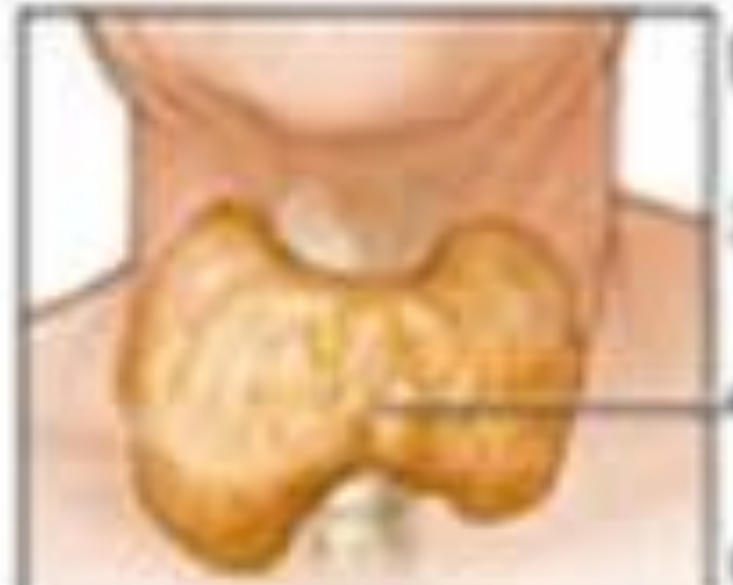

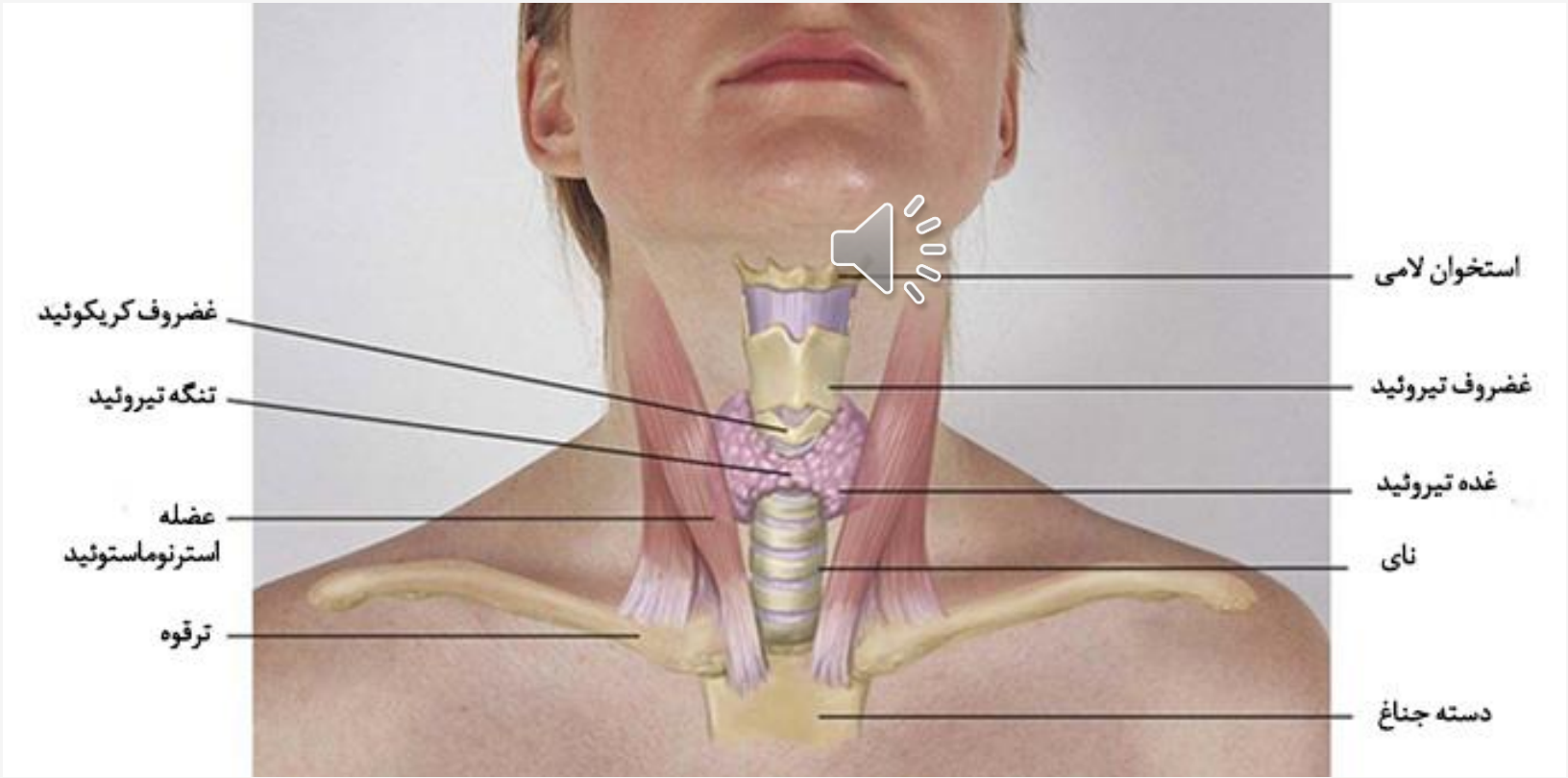

---

# Hypothyroidism

